



Diagnosis of perigraft seroma formation by use of echocardiography after modified Blalock—Taussig shunt

Omer Faruk Dogan ^{a,*}, Umit Duman ^a, Tevfik Karagoz ^b, Suheyla Ozkutlu ^b, Unsal Ersoy ^a

Received 15 September 2004 Available online 5 February 2005

KEYWORDS

Perigraft seroma; Graft compression; Echocardiography Abstract Perigraft seroma is a collection of non-secretory fibrous pseudomembrane surrounding a vascular graft, which is a collection of clear, sterile fluid. Thoracal computed tomography, Magnetic Resonance Imaging, and thoracal ultrasonography have been proposed for diagnosis of this pathology. A consecutive modified Blalock—Taussig (m-BT) shunt complicated by perigraft seroma formation, which is diagnosed using a Doppler ultrasonography (US), is presented here. © 2005 The European Society of Cardiology. Published by Elsevier Ltd. All rights reserved.

Case report

A 10-month-old female infant was referred to our clinic with cyanosis and dispnea. Echocardiographic study revealed the presence of tetralogy of Fallot and pulmonary atresia. The left mBT shunt was constructed with a 4 mm polytetrafluoroethylene (PTFE) graft. Continuously intravenous heparin was given after surgery (2 mg/kg/day) for two days

postoperatively. Following the operation, cyanosis disappeared and continuous murmur was heard on the second intercostal space. However, her oxygen saturation decreased and respiratory distress began within six days after surgery. The infant was immediately entubated. Chest X-ray showed a large and well demarcated left superior mediastinal mass, pleural effusion, and a marked tracheal displacement to the contralateral side (Fig. 1). The echocardiographic study revealed a large cystic formation at the arcus aorta and encircling of the functioning PTFE graft (Fig. 2). A continuous flow across the shunt was found, and an 80 mmHg systolic gradient was recorded from PTFE graft.

^a Department of Cardiovascular Surgery, Hacettepe University Faculty of Medicine, Ankara, Turkey ^b Department of Pediatric Cardiology, Hacettepe University Faculty of Medicine, Ankara, Turkey

^{*} Corresponding author. Birlik Mahallesi, 59, Sokak 9/1, Çankaya, 06670 Ankara, Turkey. Tel.: +90 312 495 68 98; fax: +90 312 311 04 94.

E-mail address: ofdogan@hacettepe.edu.tr (O.F. Dogan).

386 O.F. Dogan et al.

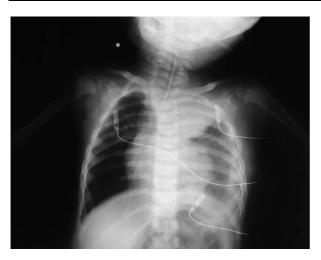

Figure 1 X-ray film showing a large and well demarcated mass in the chest of the left upper mediastinum.

Chest X-ray showed the enlargement of the mass and blood gas oxygen saturation was decreased and the patient could not be extubated after two days from entubation, and because of progressive decrement of the arterial oxygen saturation and developing signs of respiratory distress, she underwent urgent re-thoracotomy.

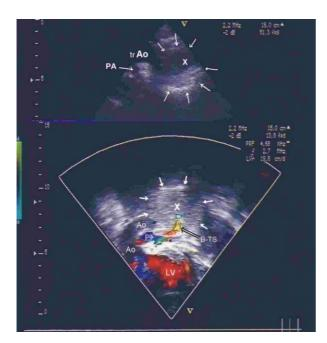

Figure 2 Subcostal transthoracic echocardiography is demonstrating a large cystic formation at the arcus aorta and encircling the functioning PTFE graft (a 80 mmHg gradient was obtained across the synthetic material). Tr-Ao: transverse aorta, Ao: Aorta, PA: Pulmonary artery, B—TS: Functioning B—T shunt in color Doppler, LV: Left Ventricle. Arrows are showing the cystic formation.

At the operation, dimension of the mediastinal mass was found as 4×5 cm (Fig. 3). Fluid was aspirated and the seroma was evacuated. There was a low degree of kinking and anterior angulation of the PTFE graft; however, thrill was palpable. As the seroma was removed, kinking and angulation of the graft was lost and oxygen saturation increased from 40-50% to 95% immediately. Postoperative course of the patient was uneventful, and she was extubated on postoperative second day. She was discharged from hospital on the fifth day without evidence. The patient was symptom free six months after operation, and there was no evidence of seroma formation in the serial echocardiographic examinations.

Discussion

Since 1976, polytetrafluoroethylene graft (Gore-Tex®) was used for modified Blalock—Taussig shunt in congenital cardiac disease. In the literature, several complications of the m-BT shunts such as thrombosis, aneurysm formation, hematoma and perigraft seroma were reported. The incidence has been reported as 6.8—9.5% following peripheral graft material, and 18.8% ratio has been reported after m-BT shunt procedure. A perigraft seroma is defined as a sterile collection of fluid in a non-secretory wall surrounding a shunt. However, the cause of seroma formation is not clear

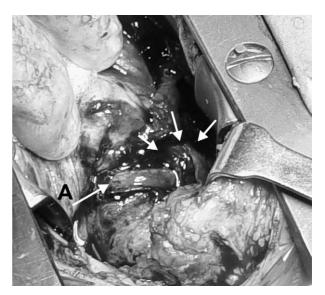

Figure 3 Surgical appearance of the seroma formation and anterior angulation of the PTFE graft shown in this figure. Arrow A is showing an angulated and functioning m-BT shunt due to posterior compression by a large seroma formation.

yet. Generally, the most widely accepted theory is handling of the PTFE graft causes leakage because of a change from a hydrophobic state into a hydrophilic one. Deptimal therapeutic strategies are not clear yet. However, the removal of the mass is obtained cure in 72% of symptomatic patients. Number of imaging techniques were defined for diagnosis of perigraft seroma such as computed tomography (CT), Magnetic Resonance Imaging (MRI) and thoracal ultrasonography. Therefore, a negative result on sonography should lead to further investigation with CT or MRI.

The Doppler US has an advantage over the other imaging techniques because it can detect shunt blood flow, and no radiation exposure in critically ill infants. In addition, US with Doppler require no patient transportation. A positive finding on sonography means that no further radiologic investigations are indicated.

In summary, the chest radiography shows the first sign of the seroma after m-BT shunt, using thoracic sonography, it is also possible to demonstrate the perigraft seroma and the function of mB-T shunt. Thoracal CT or MRI may be performed in revealing perigraft seromas. When the seroma was found in the critically cases, US has an advantage over CT and MRI because of its portability and capability for bedside use. We recommend the use of US with Doppler as a first diagnostic tool because of information about m-BT shunt functioning and infants cardiac functions at the same time. When infant cannot be extubated and they have no evidence of airway infection, although they have

a functioning m-BT shunt, perigraft seroma formation should be kept in mind.

References

- Gazzaniga AB, Elliot MP, Sperling DR, Dietrick WR, Eiseman JT, McRae DM, et al. Microporous expanded PTFE arterial prostesis for construction of aorticopulmonary shunts: experimental and clinical results. *Ann Thorac Surg* 1976;21:322-7.
- LeBlanch J, Albus R, Williams WG, Moes CAF, Wilson G, Freedom RM, et al. Serous fluid leakage: a complication following the modified Blalock—Taussig shunt. J Thorac Cardiovasc Surg 1984;88:259—62.
- Boulden TF, Tonkin ILD, Burton EM, Siedel FG, Magill HL, Hanna SL, et al. Mycotic pseudoaneursym and thrombosis of modified left Blalock—Taussig shunt. *Radiographics* 1990;10: 119–21.
- Scherer G, Roeren T, Paetz B, Hupp T, Kauffmann GW. Sonographische befunde bei perigraftreaktionen nach operativer implantation von Gefäβprothesen. Rofo 1995;162: 46–50.
- 5. McKay R. Securing of security: the polytetrafluoroethylene leak. *Cardiol Young* 1995;5:6.
- Ruud SA, McAdams HP, Cohen AJ, Midgley FM. Mediastinal perigraft seroma: CT and MR imaging. J Thorac Imaging 1994; 9:120–2.
- van Rijn RR, Berger RMF, Lequin MH, Robben SGF. Development of perigraft seroma around modified Blalock—Taussig shunts: imaging evaluation. Am J Roentgenol 2002; 178:629—33.
- Duerinck A, Atkinson D, Klitzner TS, Perloff J, Drinkwater D, i Laks H. MR imaging of surgical complications of systemicto-pulmonary artery shunts. Magn Reson Imaging 1996;14: 1099—105
- Ozkutlu S, Ozbarlas N, Demircin M. Perigraft seroma diagnosed by echocardiography a complication following Blalock—Taussig shunt. *Int J Cardiol* 1992;36:244—6.