# Proteinuria in Frasier Syndrome

Amira Peco-Antić<sup>1,2</sup>, Fatih Ozaltin<sup>3,4</sup>, Vojislav Parezanović<sup>1,5</sup>, Gordana Miloševski-Lomić<sup>2</sup>, Verica Zdravković<sup>1,6</sup>

 <sup>1</sup>School of Medicine, University of Belgrade, Belgrade, Serbia;
<sup>2</sup>Nephrology Unit, University Children's Hospital, Belgrade, Serbia;
<sup>3</sup>Pediatric Nephrology Unit, Department of Pediatrics, Hacettepe University Faculty of Medicine, Ankara, Turkey;
<sup>4</sup>Nephrogenetics Laboratory, Pediatric Nephrology Unit, Department of Pediatrics, Hacettepe University Faculty of Medicine, Ankara, Turkey;
<sup>5</sup>Cardiology Unit, University Children's Hospital, Belgrade, Serbia;
<sup>6</sup>Endocrinology Unit, University Children's Hospital, Belgrade, Serbia

### SUMMARY

**Introduction** Frasier syndrome (FS) is a genetic form of glomerulopathy, which results from mutations in the Wilms' tumour suppressor gene (*WT1*). Proteinuria in FS has been traditionally considered unresponsive to any medication and FS inevitably progresses to end stage renal failure.

**Case Outline** We present a patient with FS who had atypical clinical manifestation and unusual beneficial antiproteinuric response to renin-angiotensin system (RAS) inhibitors given in combination with indomethacin. After 13 years of follow-up, the patient is now 17-year old with normal renal functions and no proteinuria.

**Conclusion** RAS inhibitors combined with indomethacin showed beneficial effect in our patient. Thus, this combination might be the initial treatment of patients with FS. If this treatment strategy was not satisfied for at least 3 months, then CsA would be considered to be administered taking account of the nephrotoxicity and the increased risk of malignancy. Further prospective study is required to clarify this issue.

**Keywords:** steroid resistant nephrotic syndrome; Wilms' tumour suppressor gene (*WT1*); angiotensin converting enzyme (ACE) inhibitor; angiotensin receptor blocker; indomethacin

# INTRODUCTION

Frasier syndrome (FS) is a clinical entity consisting of progressive glomerulopathy with proteinuria that begins in childhood and progresses to end stage renal failure (ESRF) usually during the second decade of life. It was first reported in 1964 by Frasier et al. [1] in monozygotic twins with gonadoblastoma and pure gonadal dysgenesis. The presence of Wilms tumour (WT1) gene mutations in FS was described and characterized in 1997 by Barbaux et al. [2]. Heterozygous mutations in intron 9 of WT1 result in deficiency of the lysine, threonine, and serine (KTS)-positive isoforms. The reversion of the normal KTS positive to negative ratio from 2:1 to 1:2 disturbs a precise balance between WT1 isoforms, which is essential for normal function of WT1 in gonadal and renal development [2, 3, 4].

FS is usually presented as a female phenotype with the absent pubertal development, a male karyotype (46, XY) and gonadal dysgenesis (streak gonads) predisposing to gonadoblastoma [5]. Female (46, XX) patients with normal female genitalia may also have FS due to *WT1* mutations [6-8]. Extremely rare, Frasier mutations may be observed in 46, XY phenotypic males [9].

The most common manifestation of the renal disease in FS is steroid resistant nephrotic syndrome (SRNS) associated with the histological lesions of focal segmental glomerulosclerosis (FSGS) that slow progress to ESRF [10]. In addition, rare variants without typical histology lesions have been described [11, 12]. Nevertheless, ESRF can occur without the signs of nephrotic syndrome, even during early infancy [13, 14].

Despite many recent advances in the genetics and pathophysiology of FS [12, 14, 15], an appropriate clinical management of FS is still lacking. To date, there has been no effective treatment for this condition, and therapies to reduce proteinuria pose a major challenge for nephrologists.

We report on a long-term successful treatment of proteinuria with combination of reninangiotensin system (RAS) inhibitors and nonsteroidal anti-inflammatory drug (NSAID) in patient with FS who had unusual clinical presentation.

#### **CASE REPORT**

A four-year old girl was found to have isolated nephrotic range proteinuria during routine laboratory examination. She was the third daughter of non-consanguineous parents. The father received treatment for sarcoidosis.

Clinical examination was normal except for the skin and gingival hyperpigmentation. Sero-

#### Correspondence to:

Amira PECO-ANTIĆ University Children's Hospital 10 Tiršova Str, 11000 Belgrade Serbia

amira@udk.bg.ac.rs

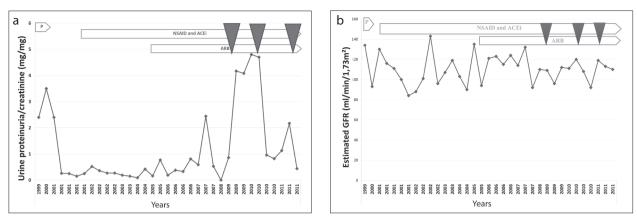

Graph 1. Trends of urinary protein/creatinine (a) and renal function (b) over time

Triangles indicate treatment discontinuation.

P - steroid therapy; ACEi - angiotensin-converting enzyme inhibitor therapy; NSAID - non-steroid antiinflammatory drug therapy (indomethacine); ARB - angiotensin II receptor blocker therapy

logic evaluation for syphilis, toxoplasmosis, rubella, hepatitis B, hepatitis C, varicella zoster, Epstein-Barr virus, Cytomegalovirus, Coxsackie, ECHO viruses, Borellia, Adenoviruses, Herpes simplex, Influenzaa A, B and Para- influenza, measles and human immunodeficiency virus were negative. Complement C3 and C4 were within normal limits. Antinuclear antibody, antibody to native DNA, anti-neutrophil cytoplasmic antibody, anti-mitochondrial and anti-Sm (Smith) antibodies were negative. Renal ultrasonographic examination did not reveal any structural abnormalities.

Endocrine investigations including baseline and ACTHstimulated cortisol values were normal. On echocardiography, moderate pericardial effusion was discovered and later proved to be resistant to therapy. Kidney biopsy revealed mesangial proliferative glomerulonephrits with moderate activity. She failed to respond to prednisone at a dose of 60 mg/m<sup>2</sup>/day, so, after 8 weeks of treatment, we decided to taper the steroid therapy gradually until it was discontinued. In the follow up, no further immunosuppressive drug was given, and, instead, captopril, an angiotensin converting enzyme inhibitor (ACEI), and indomethacin, a nonsteroidal anti-inflammatory drug (NSAID) were introduced to control the proteinuria. The dosage of each drug was increased gradually from 1 to 3 mg/kg/day. Proteinuria decreased to normal values, while glomerular filtration rate remained normal (Graph 1a). The second kidney biopsy was performed 3 years after the first biopsy. Mesangial proliferative glomerulonephritis was confirmed.

In the following years, the patient had normal growth and development but pericardial exudation gradually increased. At her age of 10 years, the cardiologist prescribed colchicine (0.25 mg/day) while indomethacin and captopril were temporarily discontinued. The treatment with colchicine was unsuccessful in terms of reducing the pericardial effusion. Pericardiocenthesis was performed due to life threatening cardiac tamponade. Serous exudate in volume of 260 ml was evacuated without relapse during the further follow-up. The comprehensive exudate analyses (cytological, biochemical, bacteriological and immunological) yielded negative findings. The treatment with captopril and indomethacin was reintroduced with the addition of angiotensin receptor blocker (ARB), valsartan. Later on, captopril was replaced by enalapril and valsartan by losartan.

At the age of 15 years, delayed puberty was diagnosed (puberty stage Tanner B1, P1 and primary amenorrhea). Ultrasonographic examination showed infantile uterus but ovaries were absent. Chromosomal analysis showed a male karyotype (46 XY). Direct sequencing of *WT1* uncovered a heterozygous donor-splice site mutation (i.e. IVS9+5G>A). Exploratory laparotomy was performed and revealed bilateral streak gonads which were removed to preclude the risk of gonadoblastoma. The histology showed no evidence of malignancy.

At the last check-up, the patient was 17 years old with body height of 175 cm, body weight of 53 kg and with blood pressure 100/60 mm Hg. The patient's glomerular filtration rate was normal (serum creatinine of 75  $\mu$ mol/l) with no apparent proteinuria (< 200 mg/day). Echocardiographic finding was normal. As of now, the patient is receiving enalapril (20 mg/day), losartan (50 mg/day), indomethacin (75 mg/day) and an appropriate hormone substitution (Cyclo-progynova).

During 13 years of follow-up, the antiproteinuric therapy (ACEI/ARB/indomethacine) was discontinued on several occasions (Graph 1b). Temporary interruptions of the drugs were associated with relapses of proteinuria. After re-administration of the drugs, favourable responses were achieved again.

#### DISCUSSION

Prevalence of FS is not known. Most of the reported patients are individual cases or small case series [1, 6-14, 15, 16-21]. Genetic analyses in patients with SRNS have revealed that FS is not as rare as previously thought. Prevalence of *WT1* splice mutations (i.e. IVS9+5G>A and IVS9+4C>T) in FS has been reported as 9.35% in the group of 32 children with SRNS [12].

Our patient had atypical clinical presentation and unusual beneficial antiproteinuric response to RAS inhibitors given in combination with NSAID. An association between FS and chronic pericardial effusion was also described in another patient with FS [22] but this association has remained unexplained. A gingival hyperpigmentation found in our patient has not been reported previously. This might be an unusual presentation of FS or may simply be a coincidental. The suspicion of underlined systemic disease led to delayed diagnosis of FS in our patient. Nowadays, it is suggested to do genetic analysis in all patients as soon as steroid resistance is confirmed to avoid unnecessary immunosuppressive therapy [20].

It has been recognized before that severe proteinuria itself is a renal toxin; if left untreated, the patients would invariably have an inexorable progression to ESRF [23, 24, 25]. The traditional assumption that proteinuria is unresponsive to any medications in genetic forms of SRNS has been questioned recently [26]. Treatment with calcineurin inhibitors was found to induce remission of proteinuria in several children with the genetic forms of SRNS [27, 28, 29] by stabilizing the actin cytoskeleton in the podocytes [26, 29, 30]. Nevertheless, therapy with calcineurin inhibitors in patients carrying WT1 mutations may be complicated by nephrotoxicity and the increased risk of malignancy. Renin angiotensin system (RAS) blockade via angiotensin converting enzyme inhibitors (ACEI) and/or angiotensin receptor blockers (ARB) is an alternative treatment to protect the remaining glomeruli from hypertrophy, intraglomerular hypertension, and progressive sclerosis, not only by lowering blood pressure but also by their antiproteinuric, antifibrotic, and anti-inflammatory properties [31]. A further reduction in urinary proteins was found when other antiproteinuric drugs, such as NSAIDs, mostly indomethacin [32, 33, 34], were given in combination with conventional RAS antagonists. Combination of post-glomerular vasodilatation by ACEI and pre-glomerular vasoconstriction by indomethacin results in reduction of the transcapillary hydraulic pressure and decrease of the capillary wall permeability. This combination has already been success-

#### REFERENCES

- Frasier SD, Bashore RA, Mosier HD. Gonadoblastoma associated with pure gonadal dysgenesis in monozygotic twins. J Pediatr. 1964; 64:740-5.
- Barbaux S, Niaudet P, Gubler MC, Grunfeld JP, Jaubert F, Kuttenn F, et al. Donor splice-site mutations in WT1 are responsible for Frasier syndrome. Nat Genet. 1997; 17:467-70.
- Koziel AB, Grundy R. Frasier and Denys-Drash syndromes: different disorders or part of a spectrum. Arch Dis Child. 1999; 81:365-9.
- Klamt B, Koziell A, Poulat F, Wieacker P, Scambler P, Berta P, et al. Frasier syndrome is caused by defective alternative splicing of WT1 leading to an altered ratio of WT1 +/-KTS splice isoforms. Hum Mol Genet. 1998; 7:709-14.
- Moorthy AV, Chesney RW, Lubinsky M. Chronic renal failure and XY gonadal dysgenesis: "Frasier" syndrome, a commentary on reported cases. Am J Med Genet. 1987; 3:297-302.
- Demmer L, PrimackW, Loik V, Brown R, Therville N, McElreavey K. Frasier syndrome: a cause of focal segmental glomerulosclerosis in a 46, XX female. J Am Soc Nephrol. 1999; 10:2215-8.
- Loirat C, Andre JL, Champigneulle J, Acquaviva C, Chantereau D, Bourquard R, et al. WT1 splice site mutation in a 46, XX female with minimal-change nephrotic syndrome and Wilms' tumour. Nephrol Dial Transplant. 2003; 18:823-5.

fully used in patients with the genetic glomerulopathy such as congenital nephrotic syndrome of the Finnish type [35] and in patients with the diffuse mesangial sclerosis [36]. To the best of our knowledge, this is the first report of FS that achieved complete remission in term of proteinuria, while the patient was only on renoprotective measures including the use of RAS inhibitors and NSAID.

In view of the consistent association of antiproteinuric efficacy with long-term renal outcome and high risk for malignancy in FS, we propose ACEI and indomethacine as the first line therapy in patients with FS. If necessary, the antiproteinuric efficacy could be enhanced by adding ARB. Such strategy would require that titration for adequate blood pressure control is followed by titration for a maximal antiproteinuric effect without increasing the side effects (i.e. reduced GFR, hyperkalemia and drug toxicity). If this treatment strategy was not satisfied for at least 3 months, then CsA would be considered to be administered taking account of the nephrotoxicity and the increased risk of malignancy [29].

In conclusion, our observation of a case presenting with an early nephrotic proteinuria associated with the skin and gingival hyperpigmentation and exudative pericarditis may expand the clinical spectrum of Frasier syndrome. ACEI/ARB and NSAID showed beneficial effect and may be appropriate therapeutic options in FS patients. If this treatment strategy was not satisfied for at least 3 months, then CsA would be considered to be administered taking account of the nephrotoxicity and the increased risk of malignancy. Further prospective study is required to clarify this issue.

## ACKNOWLEDGMENTS

The work is supported by the Ministry of Education, Science and Technological Development of the Republic of Serbia (grant no. OI175079).

- Ruf RG, Schultheiss M, Lichtenberger A, Karle SM, Zalewski I, Mucha B, et al. Prevalence of WT1 mutations in a large cohort of patients with steroid-resistant and steroid-sensitive nephrotic syndrome. Kidney Int. 2004; 66:564-70.
- Tajima T, Sasaki S, Tanaka Y, Kusunoki H, Nagashima T, Nonomura K, et al. 46 xy phenotypic male with focal segmental glomerulosclerosis caused by the WT1 splice site mutation. Horm Res. 2003; 60:302-5.
- Niaudet P, Gubler MC. WT1 and glomerular diseases. Pediatr Nephrol. 2006; 21:1653-60.
- Ito S, Hataya H, Ikeda M, Takata A, Kikuchi H, Hata J, et al. Alport syndrome-like basement membrane changes in Frasier syndrome: an electron microscopy study. Am J Kidney Dis. 2003; 41:1110-5.
- Aucella F, Bisceglia L, De Bonis P, Gigante M, Caridi G, Barbano G, et al. WT1 mutations in nephrotic syndrome revisited. High prevalence in young girls, associations and renal phenotypes. Pediatr Nephrol. 2006; 21:1393-8.
- Bache M, Dheu C, Doray B, Fothergill H, Soskin S, Paris F, et al. Frasier syndrome, a potential cause of end-stage renal failure in childhood. Pediatr Nephrol. 2010; 25:549-52.
- Buzi F, Mella P, Pilotta A, Felappi B, Camerino G, Notarangelo LD. Frasier syndrome with childhood-onset renal failure. Horm Res. 2001; 55:77-80.

- 15. Hammes A, Guo JK, Lutsch G, Leheste JR, Landrock D, Ziegler U, et al. Two splice variants of the Wilms' tumor 1 gene have distinct functions during sex determination and nephron formation. Cell. 2001; 106:319-29.
- 16. Denamur E, Bocquet N, Mougenot B, Da Silva F, Martinat L, Loirat C, et al. Mother-to-child transmitted WT1 splice-site mutation is responsible for distinct glomerular diseases. J Am Soc Nephrol. 1999; 10:2219-23.
- 17. Tsuda M, Owada M, Tsuchiya M, Murakami M, Sakiyama T. WT1 nephropathy in a girl with normal karyotype (46,XX). Clin Nephrol. 1999: 51:62-3.
- 18. Sinha A, Sharma S, Gulati A, Sharma A, Agarwala S, Hari P, et al. Frasier syndrome: early gonadoblastoma and cyclosporine responsiveness. Pediatr Nephrol. 2010; 25:2171-4.
- 19. Megremis M, Mitsioni A, Fylaktou I, Tzeli S, Komianou S, Stefanidis CJ, et al. Broad and unexpected phenotypic expression in Greek children with steroid-resistant nephrotic syndrome due to mutations in the Wilms' tumor 1 (WT1) gen. Eur J Pediatr. 2011; 170:1529-34.
- 20. Mucha B, Ozaltin F, Hinkes BG, Hasselbacher K, Ruf RG, Schultheiss M, et al. Mutations in the Wilms' tumor 1 gene cause isolated steroid resistant nephrotic syndrome and occur in exons 8 and 9. Pediatr Res. 2006: 59:325-31.
- 21. Milošević B, Bogdanović R, Kostić M, Stojanović V. Frasier syndrome diagnosed in a 4-year-old girl. Cent Eur J Med. 2012; 7(2):142-4.
- 22. Bönte A. Schröder W. Denamur E. Ouerfeld U. Absent pubertal development in a child with chronic renal failure: the case of Frasier syndrome. Nephrol Dial Transplant. 2000; 15:1688-90.
- 23. Troyanov S, Wall CA, Miller JA, Scholey JW, Cattran DC. Focal and segmental glomerulosclerosis: definition and relevance of a partial remission. J Am Soc Nephrol. 2005; 16:1061-8.
- 24. Gipson DS, Chin H, Presler TP, Jennette C, Ferris ME, Massengill S, et al. Differential risk of remission and ESRD in childhood FSGS. Pediatr Nephrol. 2006; 21:344-9.
- 25. Niaudet P. Steroid-resistant idiopathic nephrotic syndrome in children. In: Avner ED, Harmon WE, Niaudet P. editors. Pediatric

Nephrology. Philadelphia: Lippincott Williams & Wilkins; 2004. n 557-573

- 26. Bensman A, Niaudet P. Non-immunologic mechanisms of calcineurin inhibitors explain its antiproteinuric effects in genetic glomerulopathies. Pediatr Nephrol. 2010: 25:1197-9.
- 27. Gellermann J, Stefanidis CJ, Mitsioni A, Querfeld U. Successful treatment of steroid-resistant nephrotic syndrome associated with WT1 mutations. Pediatr Nephrol. 2010; 25:1285-9.
- 28 Wasilewska AM, Kuroczycka-Saniutycz E, Zoch-Zwierz W. Effect of cyclosporin A on proteinuria in the course of glomerulopathy associated with WT1 mutations. Eur J Pediatr. 2011; 170:389-91.
- 29. Constantinos J. S, Querfeld U. The podocyte as a target: cyclosporin A in the management of the nephrotic syndrome caused by WT1 mutations. Eur J Pediatr. 2011; 170:1377-83.
- 30 Faul C, Donnelly M, Merscher-Gomez S, Chang YH, Franz S, Delfgaauw J, et al. The actin cytoskeleton of kidney podocytes is a direct target of the antiproteinuric effect of cyclosporine A. Nat Med. 2008; 14:931-8.
- 31. Ruggenenti P, Schieppati A, Remuzzi G. Progression, remission, regression of chronic nephropathies. Lancet. 2001; 357:1601-8.
- 32. Perico N, Remuzzi A, Sangalli F, Azzollini N, Mister M, Ruggenenti P, et al. The antiproteinuric effect of angiotensin antagonism in human IgA nephropathy is potentiated by indomethacin. J Am Soc Nephrol. 1998; 9:2308-17.
- 33. Neugarten J, Kozin A, Cook K. Effect of indomethacin on glomerular permselectivity and hemodynamics in nephrotoxin serum nephritis. Kidney Int. 1989; 36:51-6.
- 34. Golbetz H, Black V, Shemesh O, Myers BD. Mechanism of the antiproteinuric effect of indomethacin in nephrotic humans. Am J Physiol. 1989: 256:F44-51.
- 35. Pomeranz A, Wolach B, Bernheim J, Korzets Z. Successful treatment of Finnish congenital nephrotic syndrome with captopril and indomethacin. J Paediatr. 1995; 126:140-2.
- 36. Heaton PAJ, Smales O, Wong W. Congenital nephrotic syndrome responsive to captopril and indometacin. Arch Dis Child. 1999; 81(2):174-5.

# Протеинурија у Фразијеовом синдрому

Амира Пецо-Антић<sup>1,2</sup>, Фатих Озалтин<sup>3,4</sup>, Војислав Парезановић<sup>1,5</sup>, Гордана Милошевски-Ломић<sup>2</sup>, Верица Здравковић<sup>1,6</sup>

<sup>1</sup>Медицински факултет, Универзитет у Београду, Београд, Србија;

<sup>2</sup>Нефролошко одељење, Универзитетска дечја клиника, Београд, Србија;

<sup>з</sup>Јединица за педијатријску нефрологију, Одељење педијатрије, Медицински факултет Универзитета "Хацетепе", Анкара, Турска; 4Лабораторија за нефрогенетику, Јединица за педијатријску нефрологију, Одељење педијатрије, Медицински факултет Универзитета "Хацетепе", Анкара, Турска;

5Кардиолошко одељење, Универзитетска дечја клиника, Београд, Србија;

<sup>6</sup>Ендокринолошко одељење, Универзитетска дечја клиника, Београд, Србија

#### КРАТАК САДРЖАЈ

Увод Фразијеов (Frasier) синдром (ФС) је наследна гломерулопатија која настаје као последица мутације супресорног гена Вилмсовог (Wilms) тумора (WT1). Традиционално је схватање да се протеинурија у ФС не може лечити и да се ова болест неминовно завршава терминалном слабошћу бубрега.

Приказ болесника Представљамо болесника са ФС који је имао нетипичну клиничку слику и необично добар одговор на лечење инхибиторима ренин-ангиотензин система (РАС) и индометацином. После 13 година лечења седамнаестогодишњи болесник има нормалну општу функцију бубрега и нормалну протеинурију.

Закључак Инхибитори РАС у комбинацији с индометацином показали су повољно дејство на исход лечења приказаног болесника са ФС. Можда би ова комбинација лекова могла бити избор почетне терапије за ове болеснике. Ако ова терапија нема повољан ефекат у року од најмање три месеца, онда долази у обзир циклоспорин, с тим да се мора водити рачуна о његовом нефротоксичном и онкогеном дејству. Потребна су даља проспективна истраживања да би се утврдио терапијски протокол за ФС.

Кључне речи: стероид-резистентни нефротски синдром; супресорни ген 1 Вилмсовог тумора (WT1); инхибитор ангиотензин-конвертујућег ензима (АСЕ); блокатор рецептора ангиотензина; индометацин

Примљен • Received: 14/02/2012

Прихваћен • Accepted: 30/04/2013